

J . GIRON – P . FAJADET

H , 72 ans

Bilan de tumeur du rein droit

Accident de voiture il y a 30 ans

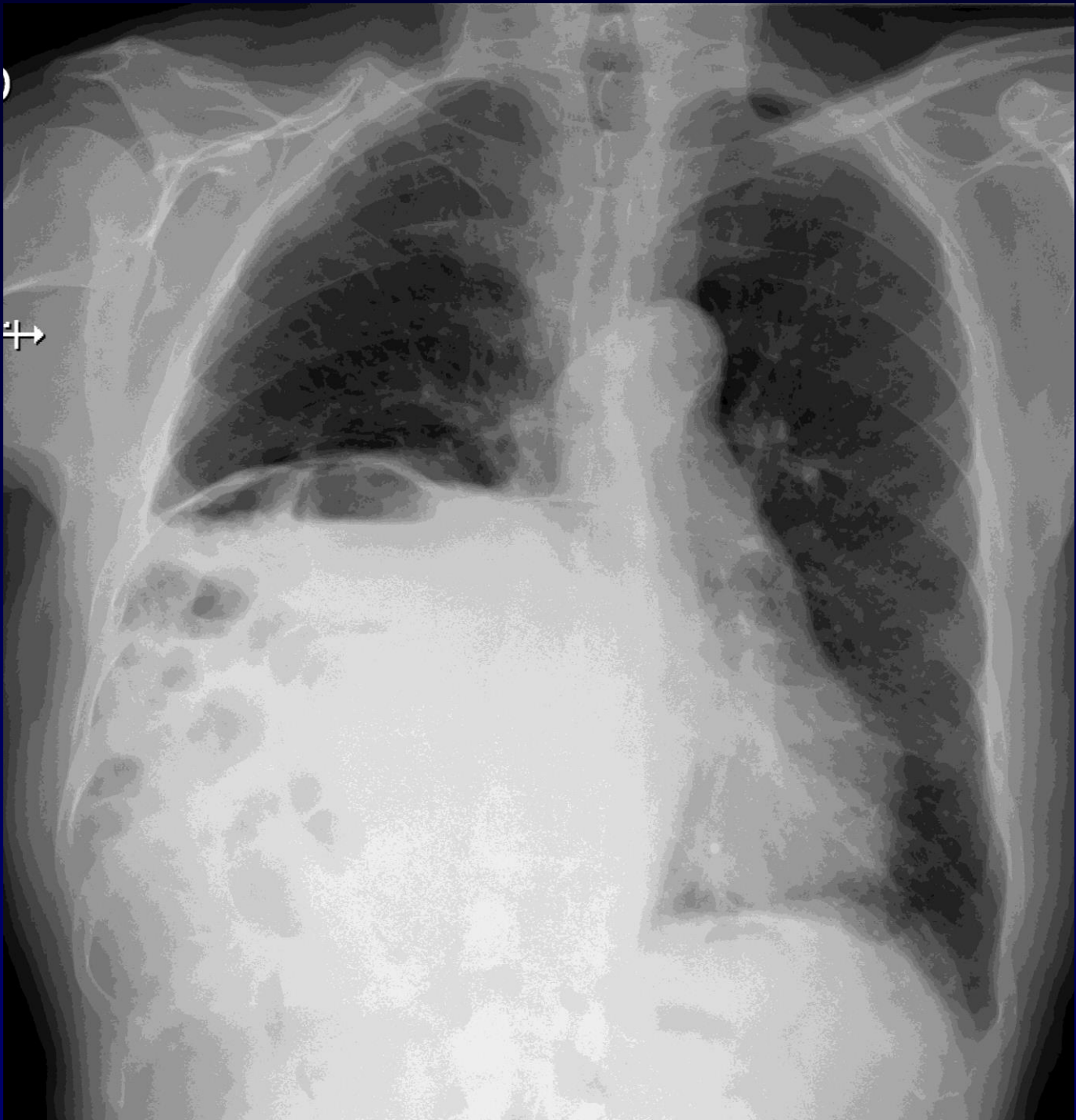

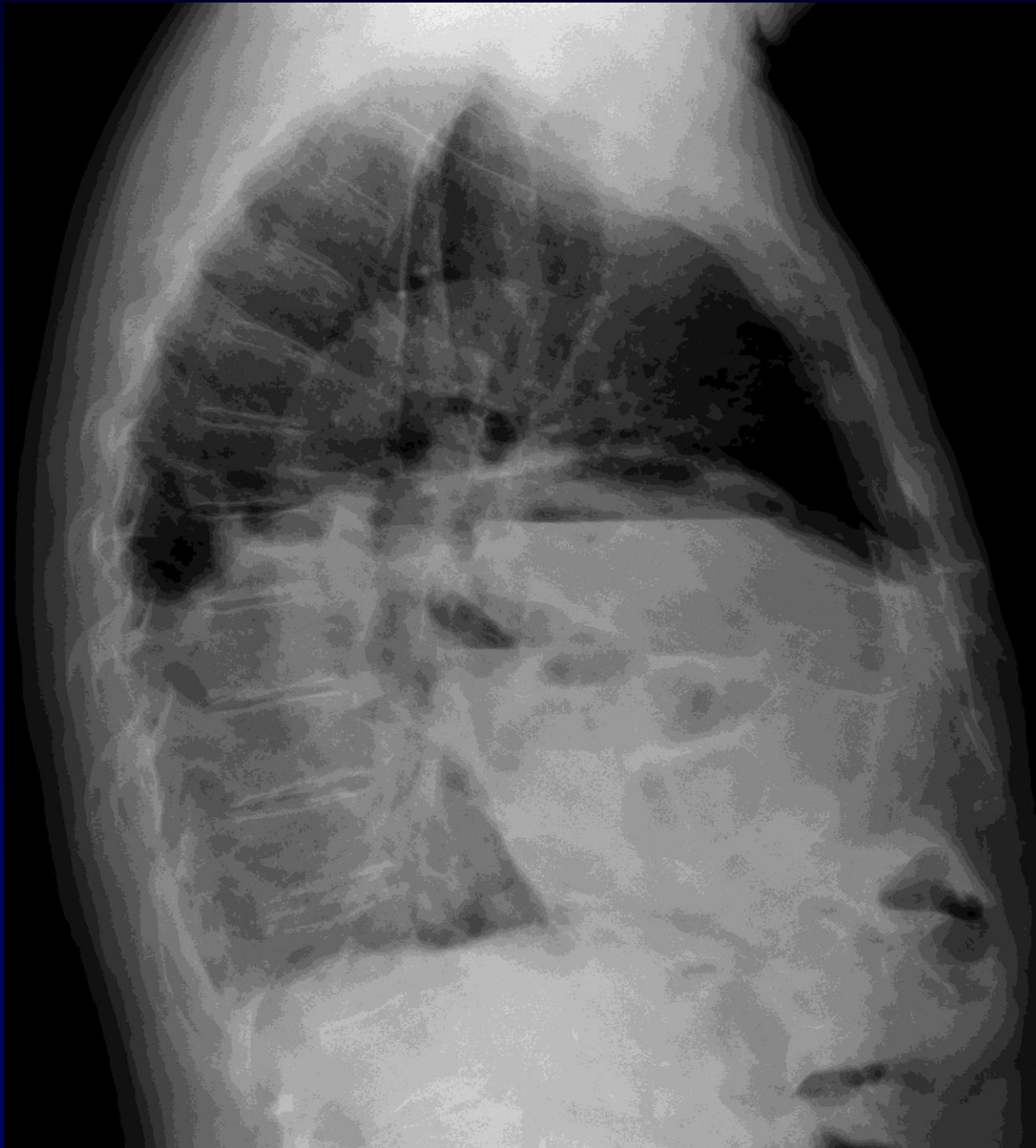

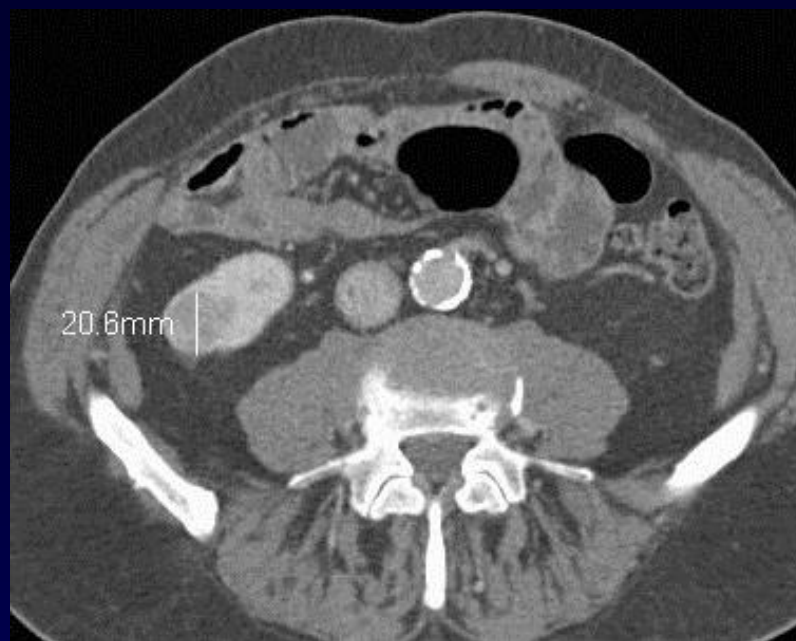

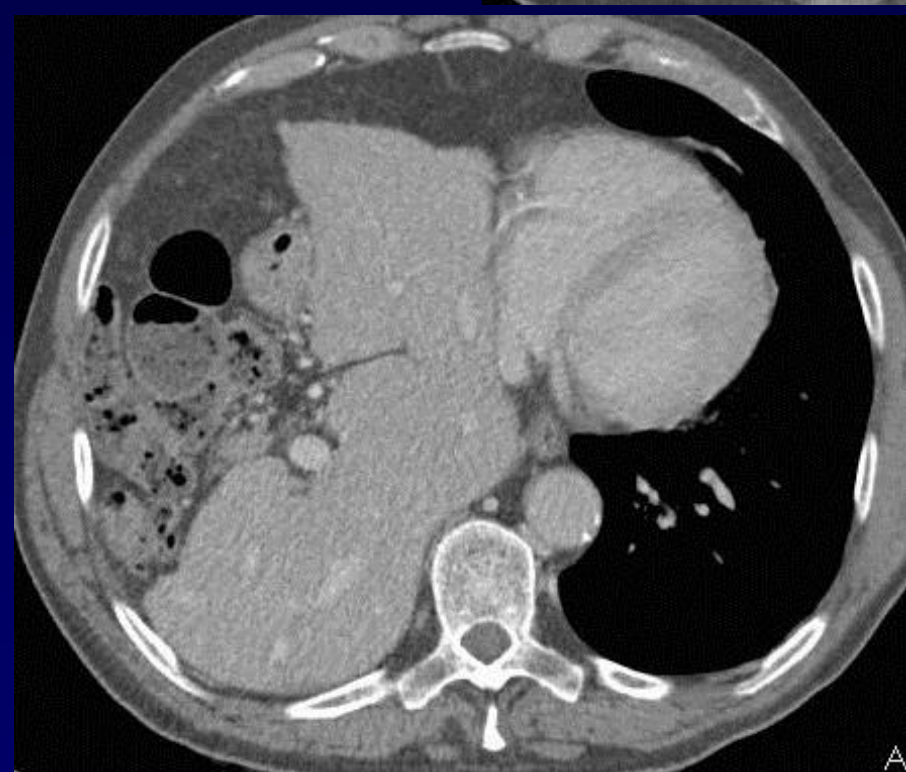

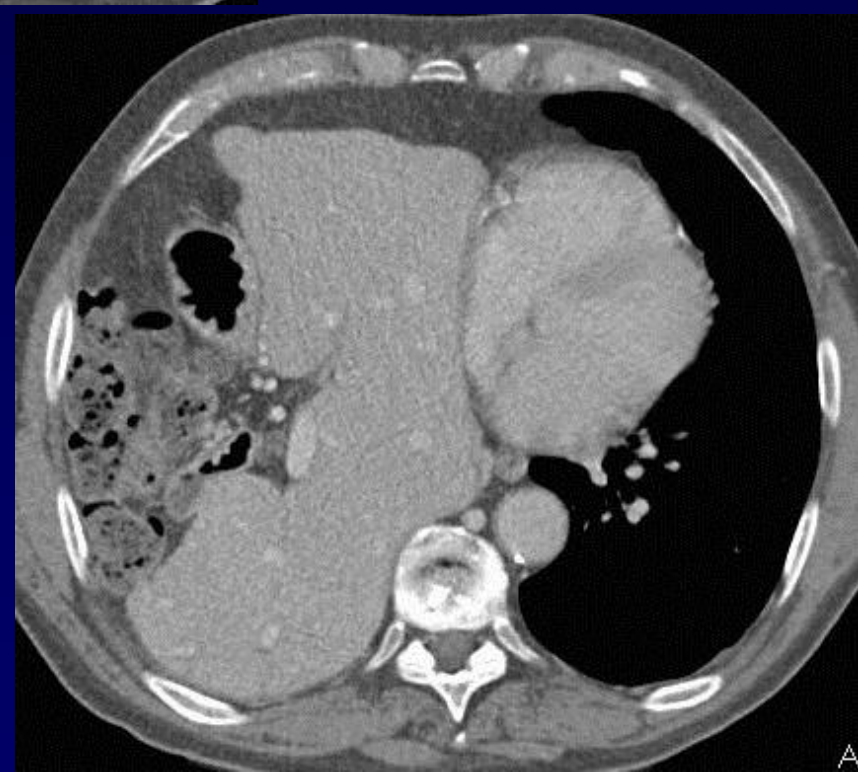

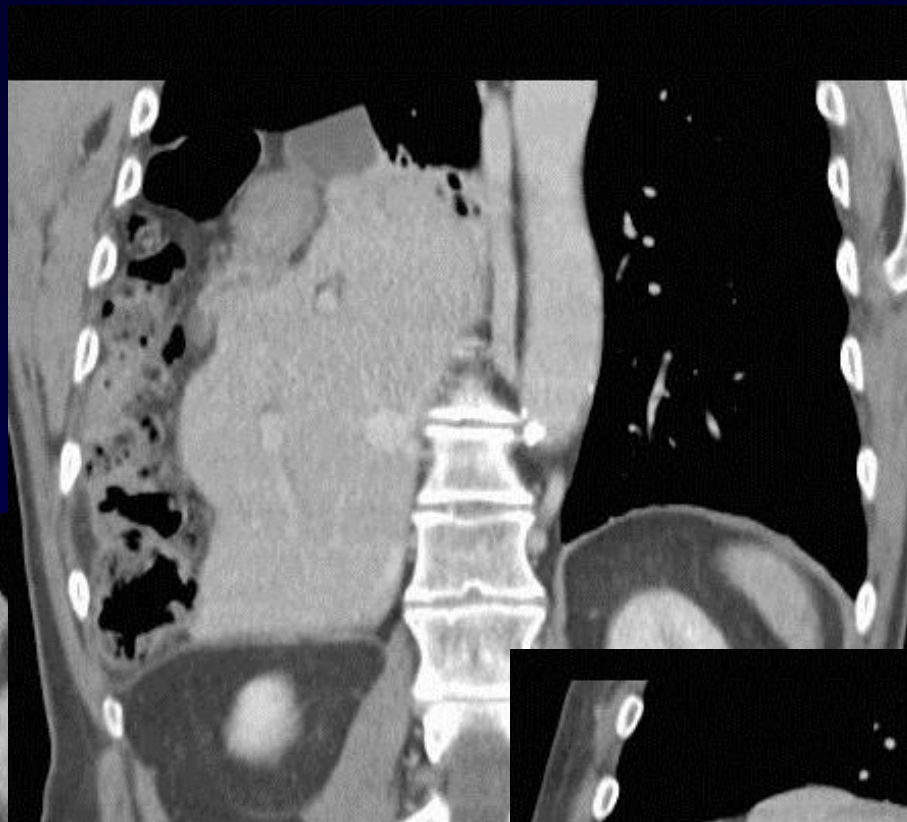

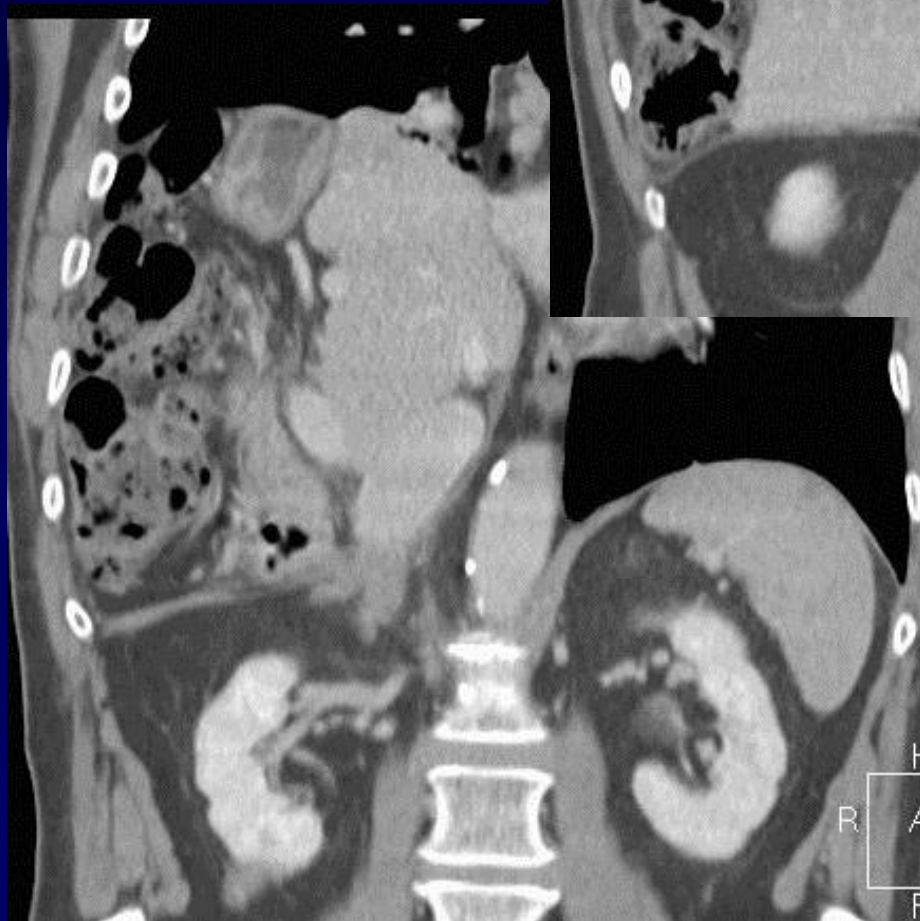

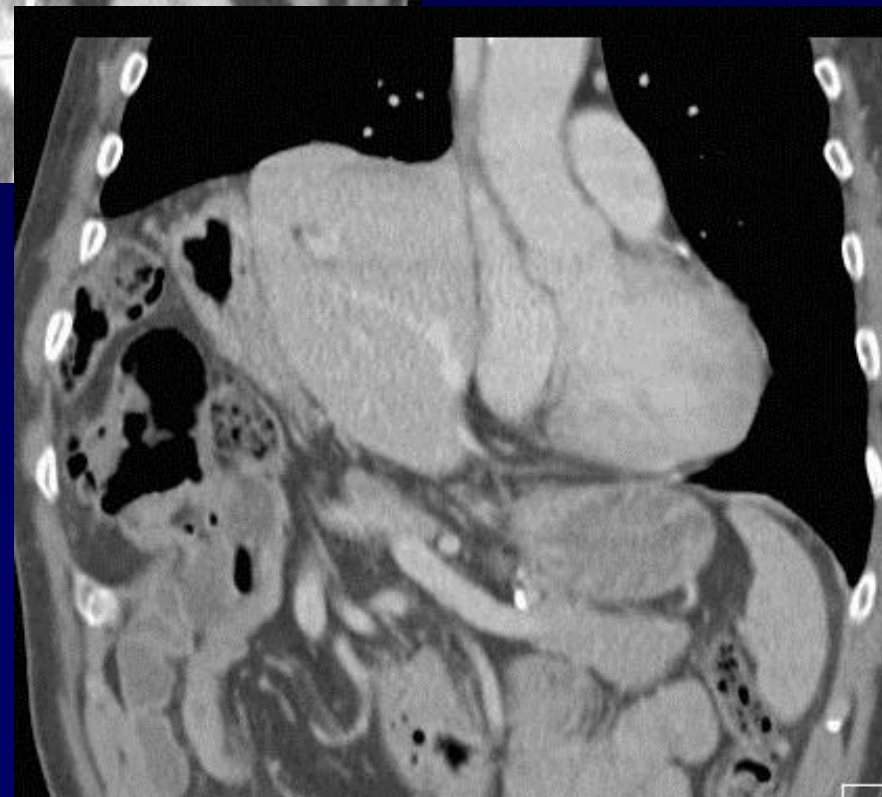

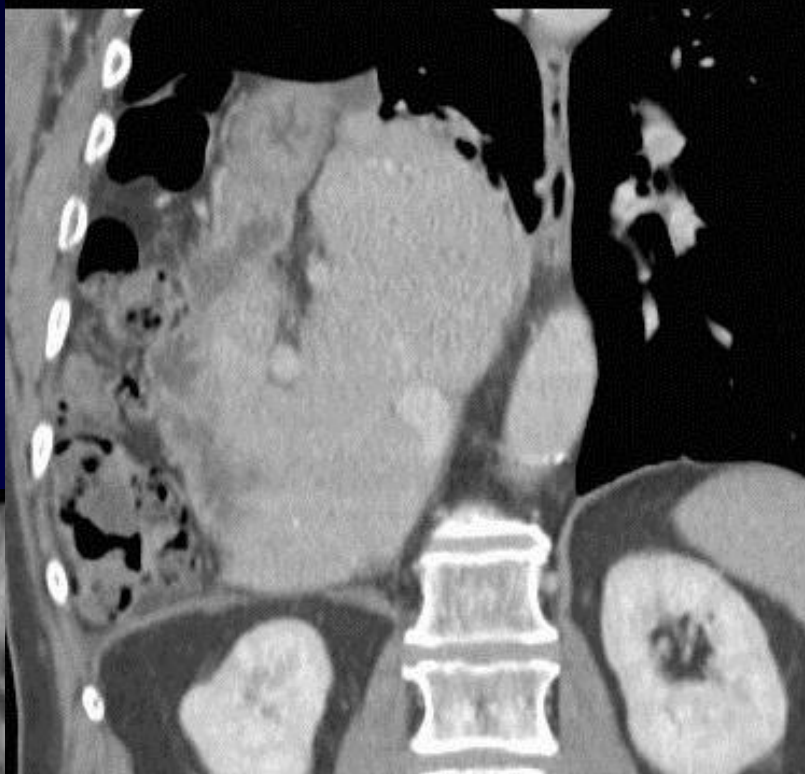

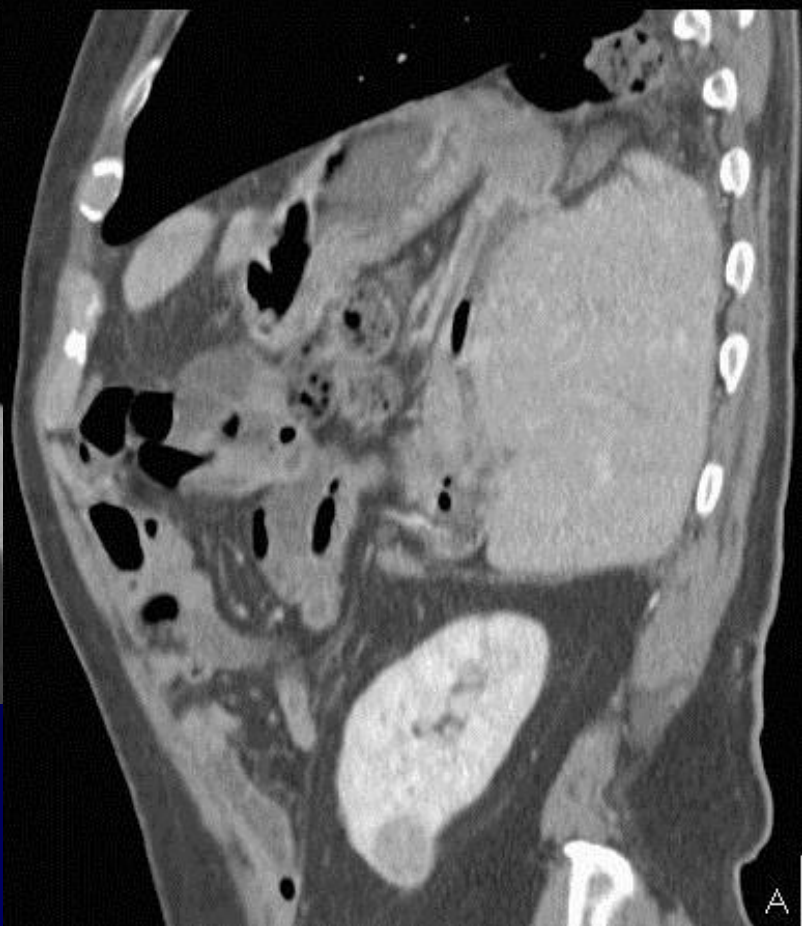

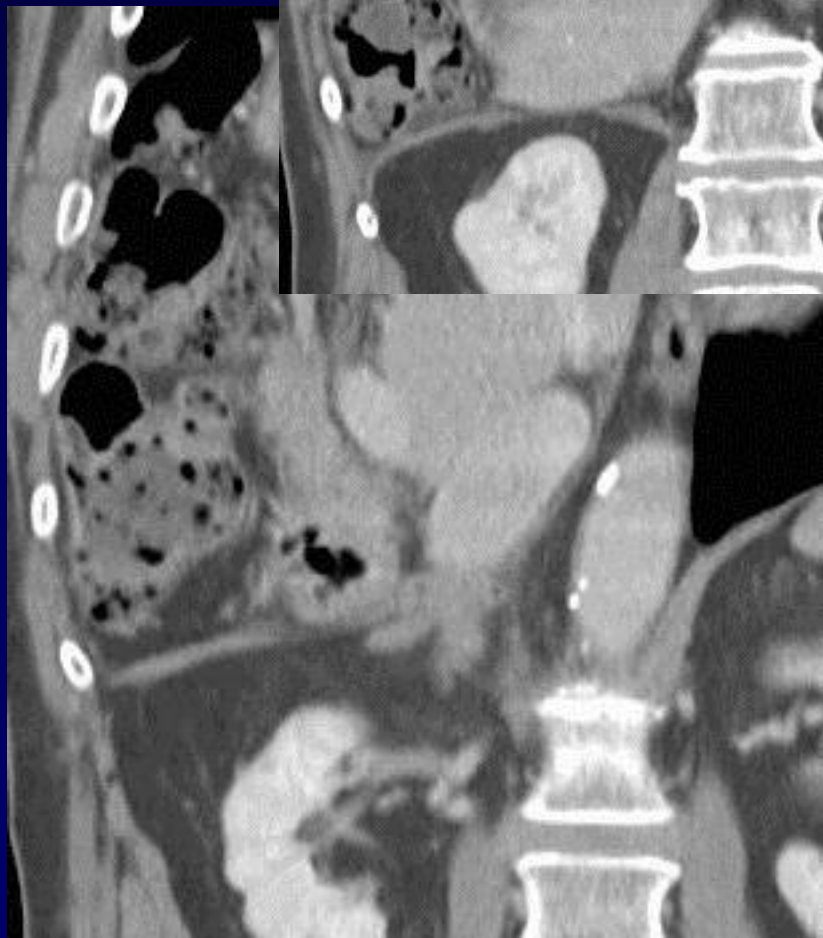

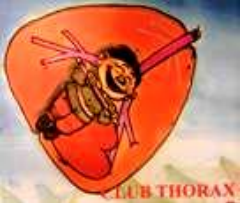

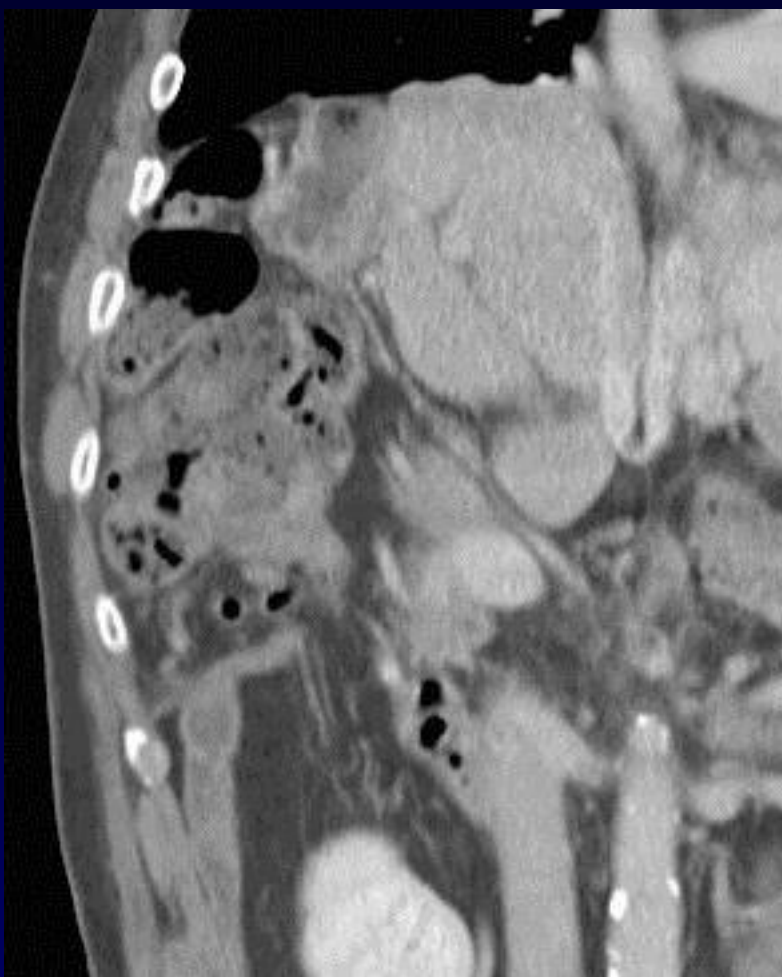

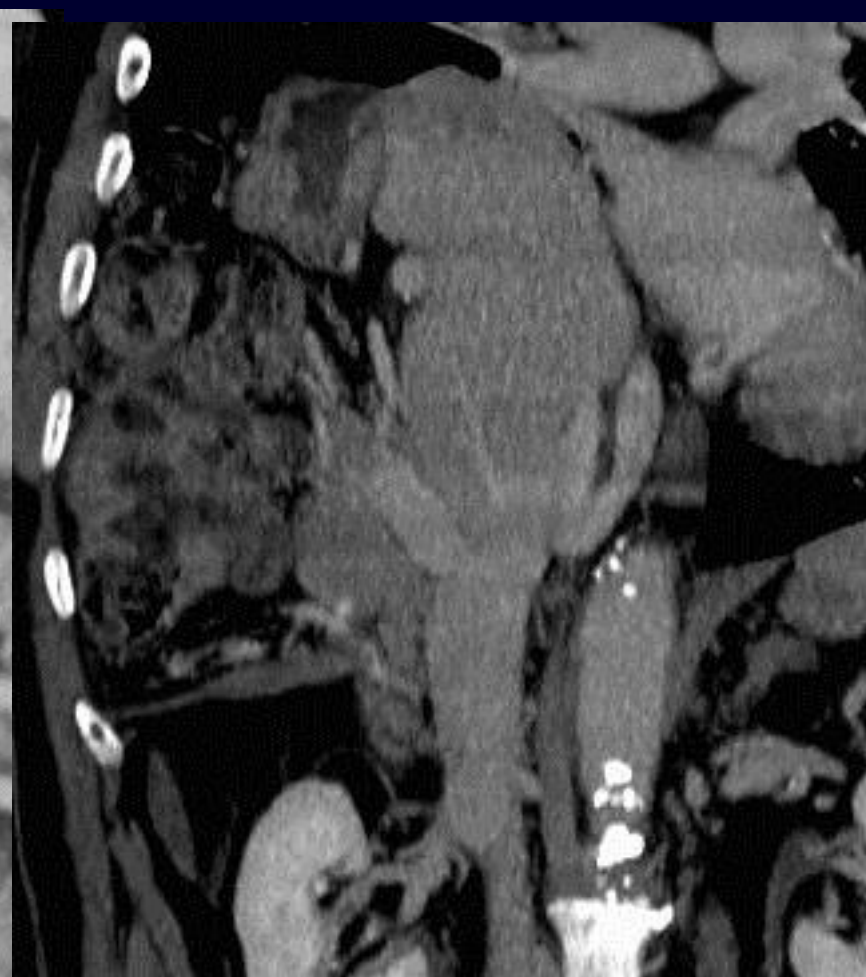

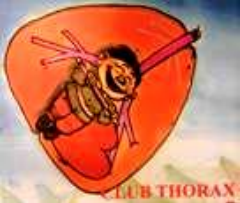

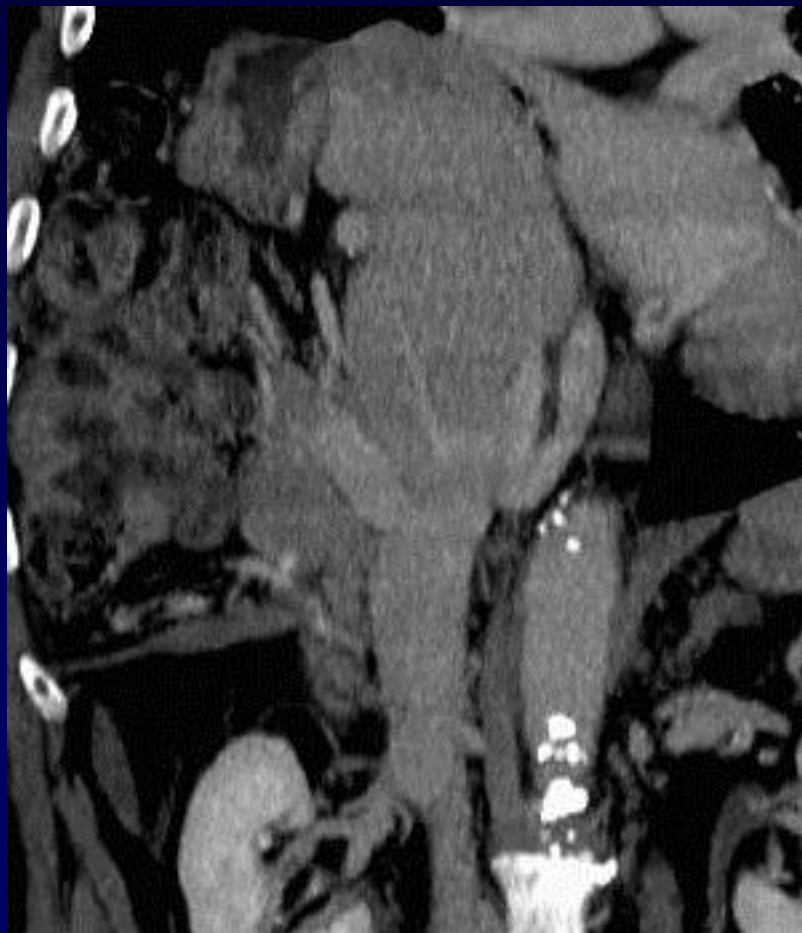

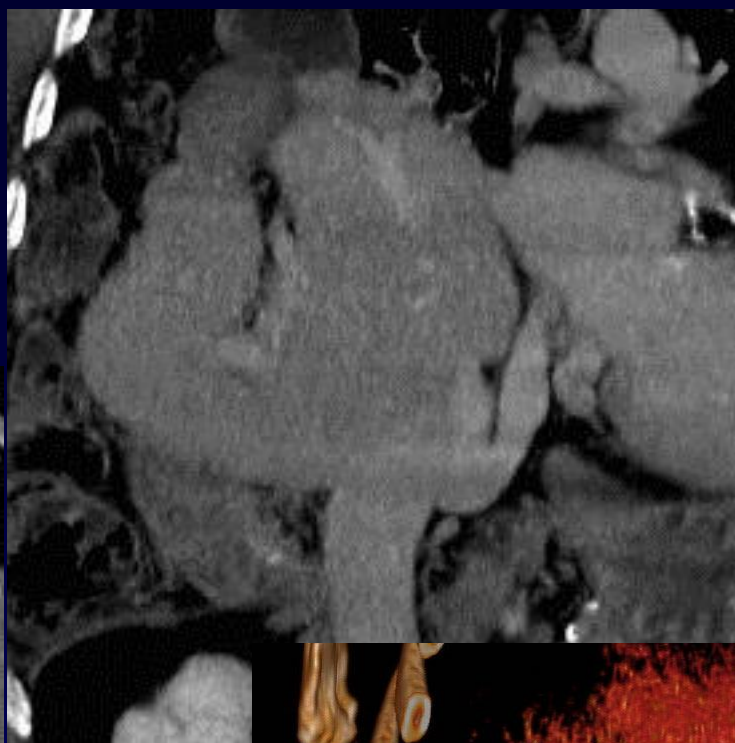

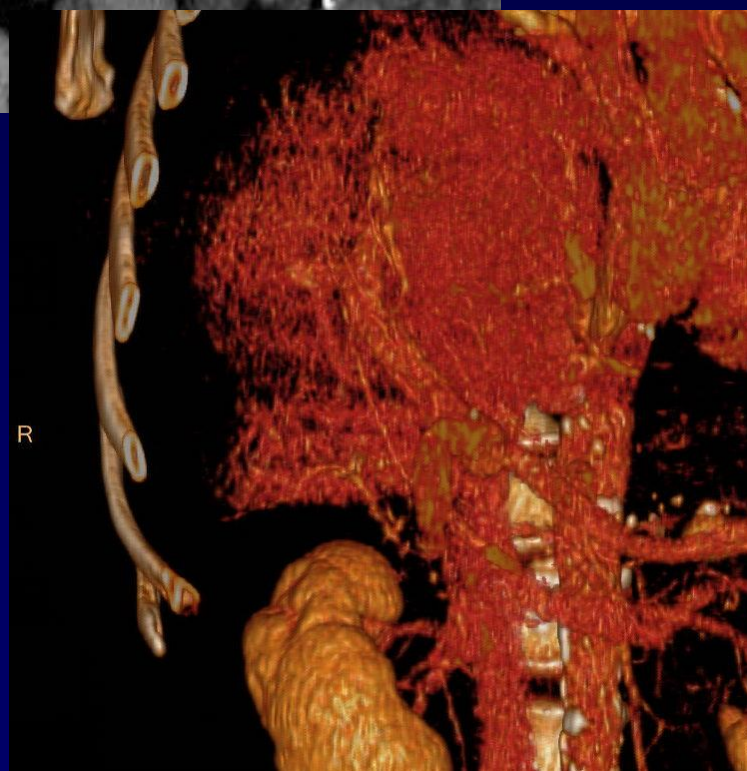

Diagnostic ?



Diagnostic :

Rupture de la coupole droite avec passage intra thoracique du foie et du colon droit, king-king cavo- sus hépatique

CAT: pas de chirurgie, « bien supporté » vs risque ++ vasculaire lors de la reincorporation hépatique.